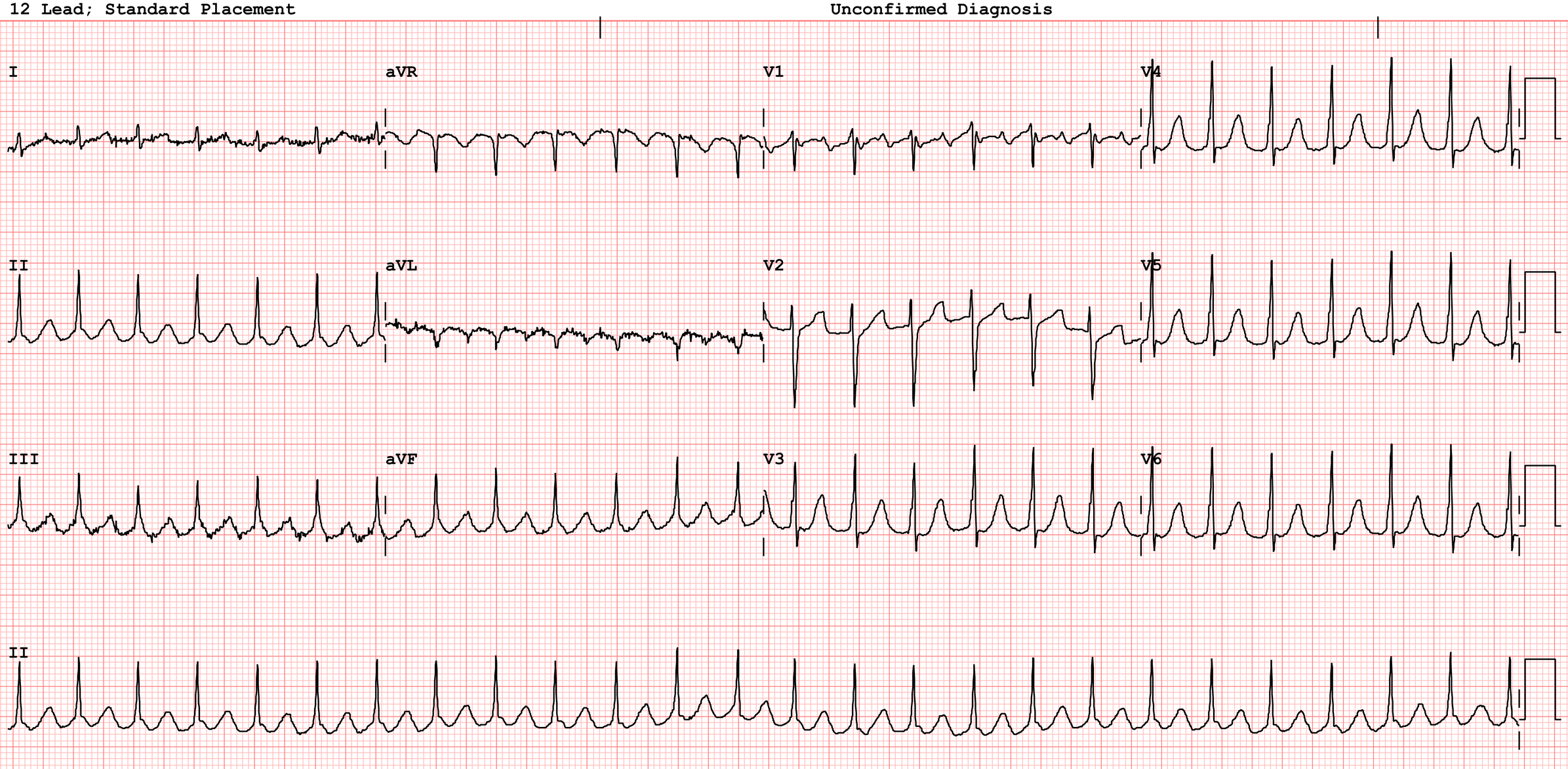
SUNKARI SOUNDARYA 14/04/2021 15:26:03

45 Years Female SRINIVASA HEART CENTRE,HNK,WGL.

Rate	148	. ATRIAL FIBRILLATION	? atrial activity
RR	405	. VENTRICULAR PREMATURE COMPLEX	V complex w/ short R-R interval
PR		. MINIMAL ST DEPRESSION, INFERIOR LEADS	ST <-0.04mV, II III aVF
QRSD	104	. MINIMAL ST ELEVATION, LATERAL LEADS	ST >0.06mV, I aVL V5 V6
QT	310	. BORDERLINE PROLONGED QT INTERVAL	QTc >485mS
QTcB	487		
QTcF	419		
--AXIS--			
P			
QRS	80		
T	66		

- ABNORMAL ECG -

12 Lead; Standard Placement Unconfirmed Diagnosis



Device: Speed: 25 mm/sec Limb: 10 mm/mV Chest: 10.0 mm/mV F 60~ 0.15-150 Hz 100B CL P?